

Deep Back Muscles (image credit: Anatomy & Physiology Seeley Stephens Tate)

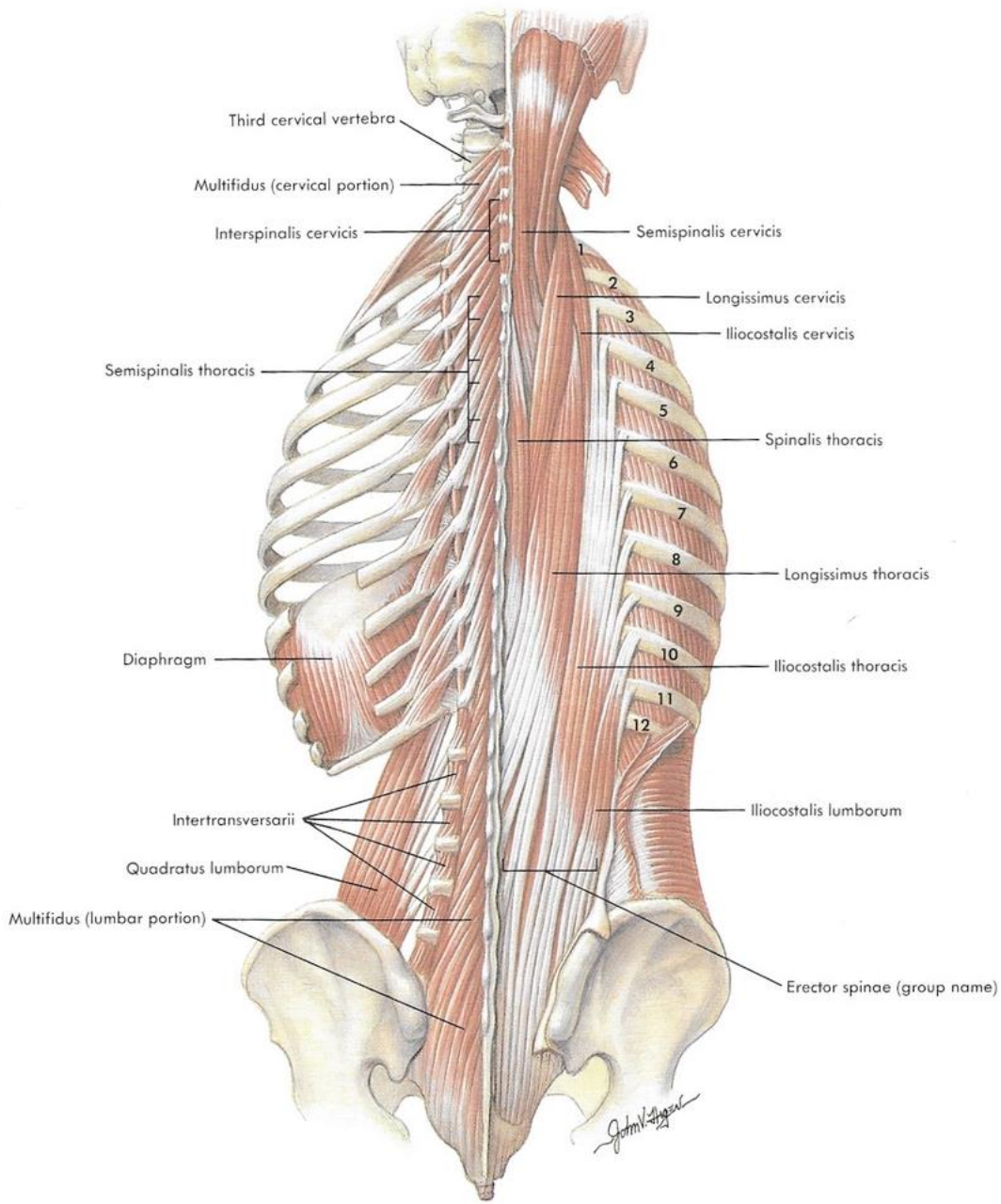

Figure 11-14 Deep back muscles. On the right, the erector spinae group of muscles is demonstrated. On the left, these muscles have been removed to reveal the deeper back muscles.